What is the best diagnosis?

- A. Eccrine spiradenoma
- B. Extra-thoracic thymoma
- C. Cutaneous lymph node
- D. Cutaneous pseudolymphoma
- E. Follicle Center B-cell lymphoma

Cutaneous Lymph Node

Pearls



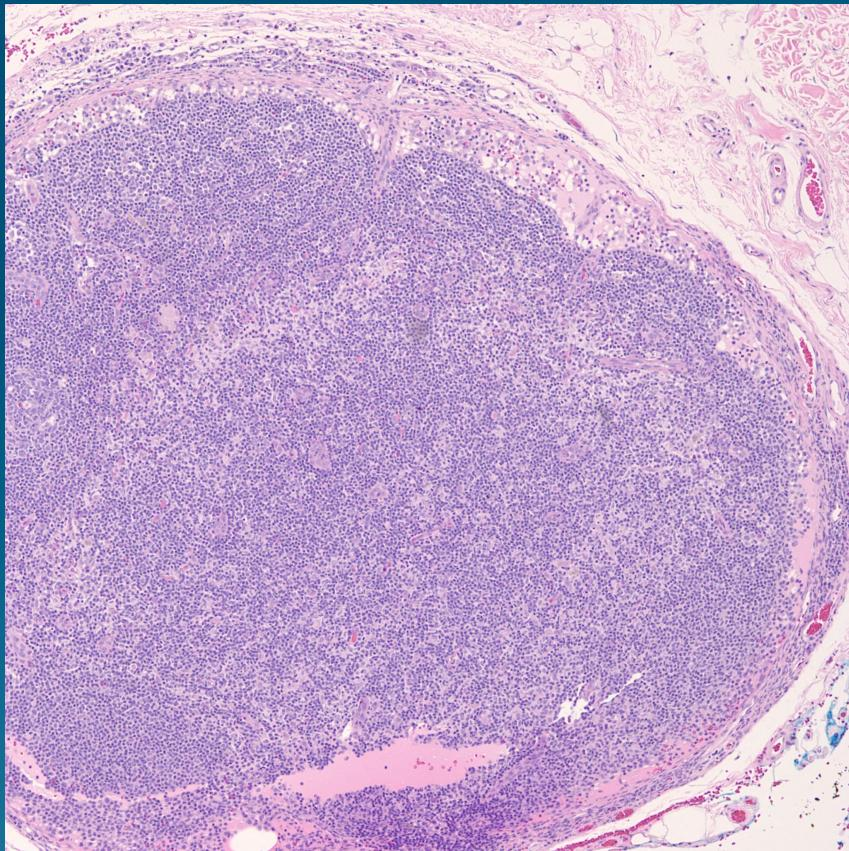

- May be incidental finding
- Circumscribed collection of lymphoid cells with variable germinal centers and sinus histiocytosis
- Must see sub-capsular sinus to establish a true lymph node and not a reactive lymphoid hyperplasia